ELISHETTI RAMAKRISHNA 10/02/2024 10:48:50

27 Years Male SRINIVASA HEART CENTRE,HNK,WGL.

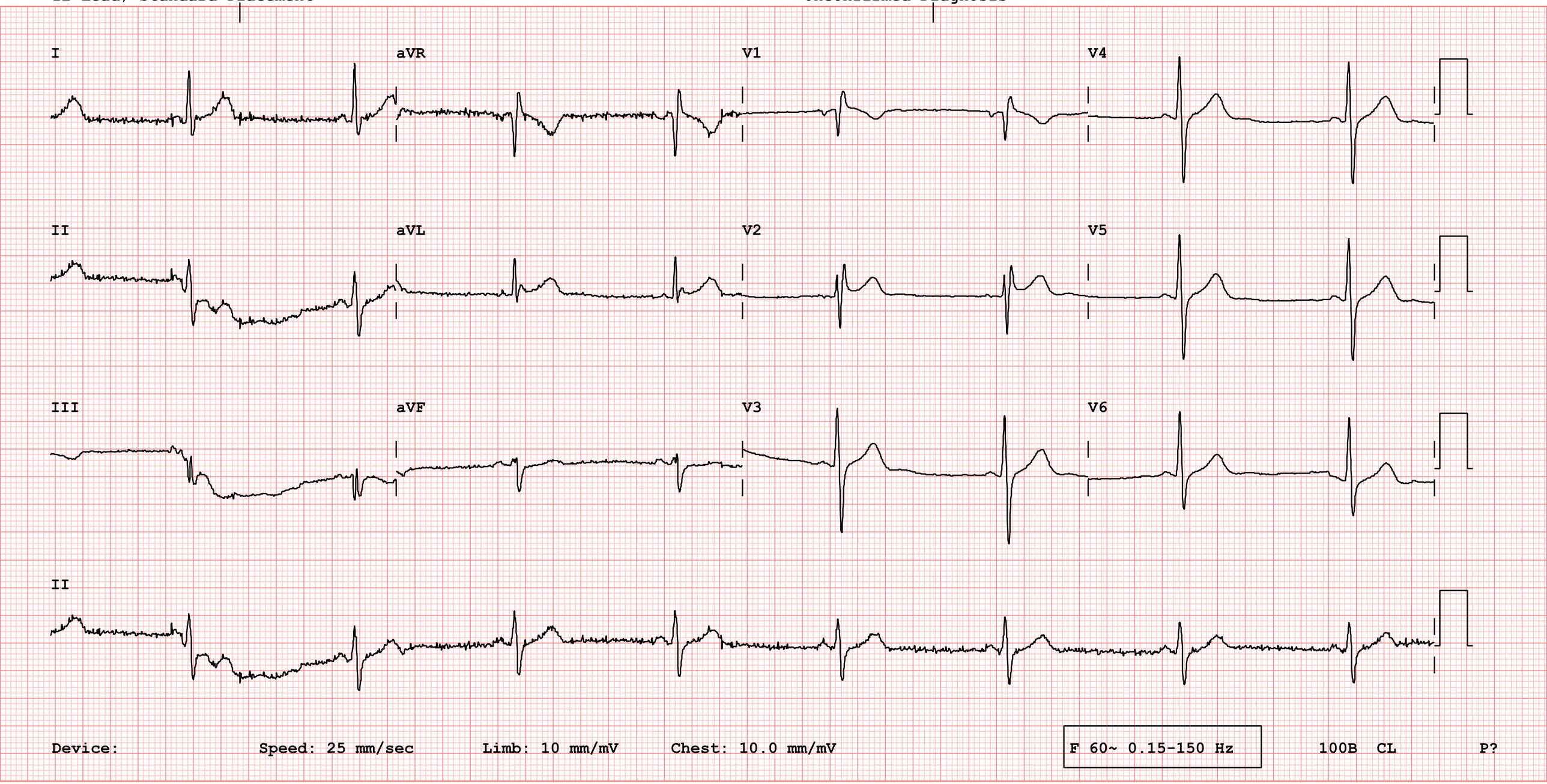
Rate	50	. SINUS RHYTHM	normal P axis, V-rate 50- 99
RR	1200	. VENTRICULAR PREMATURE COMPLEX	V complex w/ short R-R interval
PR	129	. LEFT AXIS DEVIATION	QRS axis (-30,-90)
QRSD	101	. ANTERIOR INFARCT, ACUTE (LAD)	ST >0.25mV, V2-V5
QT	408	. LATERAL LEADS ARE ALSO INVOLVED	lat Q or ST-T abnormalities
QTcB	372	. BASELINE WANDER IN LEAD(S) V3,V4,V5,V6	
QTcF	384		
--AXIS--			
P	46		
QRS	-30		
T	4		

- ABNORMAL ECG -

>>> Acute MI <<<

12 Lead; Standard Placement

Unconfirmed Diagnosis



Device: Speed: 25 mm/sec Limb: 10 mm/mV Chest: 10.0 mm/mV F 60~ 0.15-150 Hz 100B CL P?